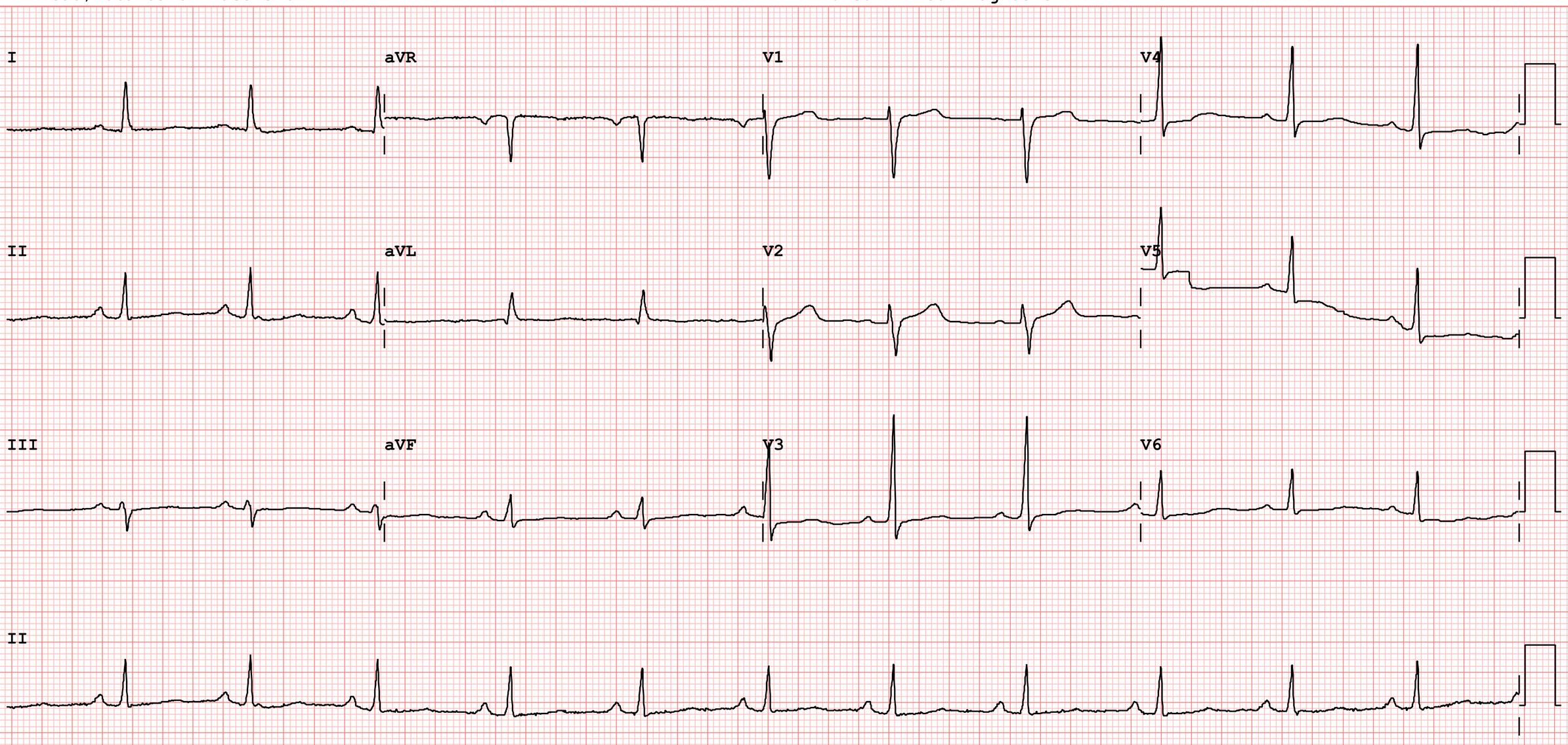
PINNINTI VIMALA 08/10/2024 17:35:08

58 Years Female SRINIVASA HEART CENTRE,HNK,WGL.

Rate	70	. SINUS RHYTHM	normal P axis, V-rate 50- 99
RR	857	. BORDERLINE T WAVE ABNORMALITIES	T/QRS ratio < 1/20 or flat T
PR	188	. PROLONGED QT INTERVAL	QTc >510mS
QRSD	99		
QT	535		
QTcB	578		
QTcF	563		
--AXIS--			
P	69		
QRS	25		
T	72		

- ABNORMAL ECG -

12 Lead; Standard Placement Unconfirmed Diagnosis



Device: Speed: 25 mm/sec Limb: 10 mm/mV Chest: 10.0 mm/mV F 60~ 0.15-150 Hz 100B CL P?